

RADIOGRAPHIC QUIZ

1. What is the most relevant finding?

- Perihilar adenopathy
- Bilateral upper lobe cavitation
- Cystic lucencies
- Blunting of the posterior costophrenic angles
- Peripheral atelectasis
- Apical lung scarring

2. Which infectious process would be most compatible with the findings?

- Primary TB
- Reactivation TB
- Cryptococcus
- Invasive aspergillosis
- PCP (pneumocystis pneumonia)

3. Should the patient be offered HIV screening?

- Yes
- No



Answer to Quiz Page 31/32



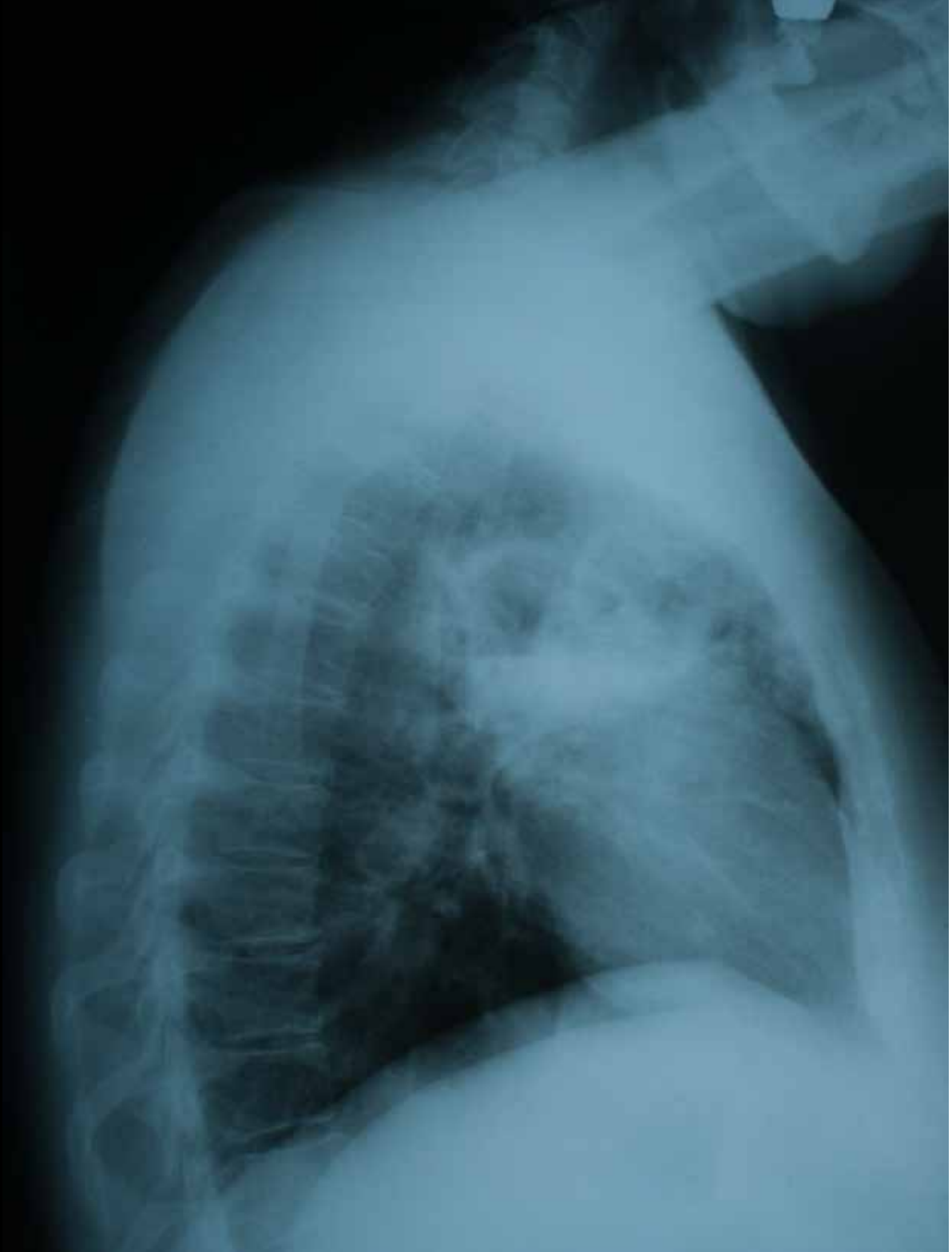

• *Please respond ...*

*Julio Manuel Díaz Riverol*¹

40 year-old female patient with history of cough for the last month.
Lateral view and PA of the chest is shown below.

¹ MD, Radiologist, Belize Healthcare
Partners, Belmopan Medical Imaging Center
Email: diazriverol@hotmail.com

