

# Radiographic quiz

*Julio Manuel Díaz Riverol<sup>1</sup>, Virginia Smith<sup>2</sup>*

27 year old female who arrived at the diagnostic department to have a T-tube cholangiogram done. Oblique view radiography of the T-tube cholangiogram is shown below

- a. Describe the radiographic findings.
- b. What is your probable diagnosis?



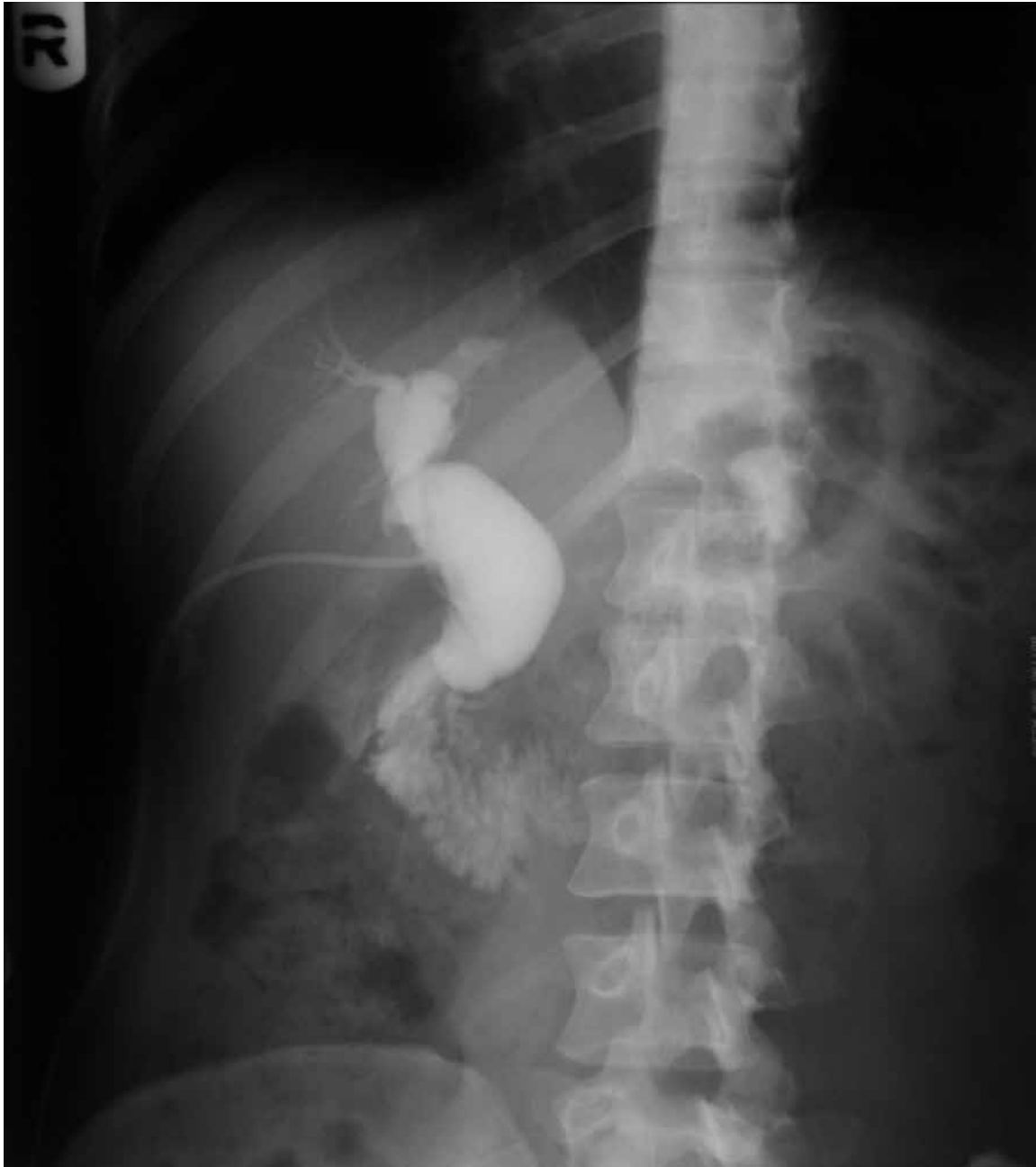

<sup>1</sup> Corresponding author: Julio Manuel Díaz Riverol MD, Radiologist, Belize Healthcare Partners, Belmopan Medical Imaging Center. Email: diazriverol@hotmail.com

<sup>2</sup> MD, Radiologist, Belize Healthcare Partners, Belmopan Medical Imaging Center